

Scholar Journal of Applied Sciences and Research

Immediate Implants Placed in Infected Sockets Using Photodynamic Therapy

Ahmed Nagi Alghandour^{1*}
Tarek Elsharkawy¹
Mohamed Elshalkamy²
Abdelbadee Abdollah²

¹Oral and Maxillofacial Surgery, Faculty of Oral and Dental Medicine, Cairo University, Egypt

²Oral and Maxillofacial Surgery, Faculty of Dentistry, Suez Canal University, Egypt

Abstract

Purpose: The aim of this study is to assess the outcome of immediate implants used to replace teeth with periapical infections after application of photo activated disinfection device (PAD) in the infected sockets.

Patients and methods: This study conducted on a total of 24 immediate implants in patients who need extraction of at least two teeth that are non-restorable with periapical infection. Patients age was ranging from 20 to 50 years. Patients randomly divided into two groups, each group received 12 implants:Group I (Control group): The socket in this group debrided using 2.5 ml of Chlorohexidine0.1%. Group II (Study group): The socket in this group disinfected by photodynamic therapy.

Results: The result showed significant pain reduction, less edema, more bone stability, more bone density and less pocket depth in the sockets treated by photodynamic therapy than by cholorohexidine.

Conclusion: Immediate implant placement can be considered as a safe, effective and predictable treatment option for restoration of fresh postextraction infected socket when appropriate preoperative procedures are taken to clean and decontaminate the surgical sites especially after photodynamic therapy.

Keywords: Dental implant, Immediate implant, Photodynamic therapy, Infected sockets, Healing, Periimplantitis, Photosensitizer, Disinfection.

Introduction

Decreasing patient discomfort and reducing treatment time, while achieving high predictability and an excellent esthetic outcome, are goals for the development of clinical dental implant protocols [1]. Immediate implant placement in postextraction sites, without waiting for the site to heal, is a treatment modality that has received reported in the literature and has shown favorable results [1].

The presence of residual infection in a proposed implant site is often seen as a contraindication for implant placement because of the risk of microbial interference with the healing process, but it has been shown in human and animal studies that implants can be successfully placed in postextraction infected sites [2].

The placement of implant immediately after tooth extraction with periapical lesion is still a debate and requires more studies to be conducted [3,4]. However, Douglas stated that in sockets with 3-4 intact walls, good primary stability and minimal periodontal resorption, immediate implantation is a safe procedure [5]. A report by Siegenthaler

Article Information

Article Type: Research
Article Number: SJASR108
Received Date: 09 March, 2018
Accepted Date: 14 April, 2018
Published Date: 19 April, 2018

*Corresponding author: Dr. Ahmed Nagi Alghandour, Oral and Maxillofacial Surgery, Faculty of Oral and Dental Medicine, Cairo University, Egypt. E-mail: mailto:the_genius_ana@hotmail.com

Citation: Alghandour AN, Elsharkawy T, Elshalkamy M, Abdollah A (2018) Immediate Implants Placed in Infected Sockets Using Photodynamic Therapy. Sch J Appl Sci Res Vol: 1, Issu: 1. (43-48).

Copyright: © 2018 Alghandour AN, et al. This is an openaccess article distributed under the terms of the Creative Commons Attribution License, which permits unrestricted use, distribution, and reproduction in any medium, provided the original author and source are credited. and Lindeboom suggested that the complication rates with implants placed in the infected sites compared to those of non-infected sites are almost the same [6]. Novaes and Novaes in their study stated success by few pre and post-operative measures including antibiotic administration, meticulous cleaning and alveolar debridement [4].

Photodynamic therapy or light-activated disinfection is a technology based on the production of free oxygen radicals capable of affecting the membranes of microorganisms [7]. The technique is composed of a photosensitizer substance such as toluidine blue that can be activated by light with specific wavelength. The photosensitizer after its activation produces energy capable of transforming the surrounding oxygen into free radicals; the free radical then attacks the exposed microorganisms [8].

Photodynamic chemotherapy may be used in dentistry to reduce the bacterial load in cases of periodontal lesions, peri-implantitis and during root canals [9].

Materials and Methods

This study conducted on a total of 24 immediate implants in patients who need extraction of at least two teeth that are non-restorable with periapical infection. Patients age was ranging from 20 to 50 years. They were selected and treated in the clinic of Oral and Maxillofacial surgery Department, faculty of Dentistry, Suez Canal University.

Inclusion criteria for patient selection

- · Patients should be free of any chronic systemic disease that may contraindicate the surgery or negatively affect the healing after surgery.
- · Patients should be free of any severe psychological or mental problems.
- · Teeth with normal alignment in dental arch with proper inter-arch relationship.
- · Teeth should have intact surrounding alveolar bone and have at least 2 mm of sound bone beyond the root apices.
- \cdot Badly decayed non-restorable with periapical infection teeth.
 - · Patients should have proper oral hygiene maintenance.
 - · Implants placed in maxilla and/or mandible bilaterally.

Exclusion criteria for patient selection

- · Pregnant females.
- · Presence of dehiscence or fenestration of the bony walls.
 - · Patients received irradiation therapy.
 - · Smokers.
 - · Alcohol or drug abusers.
- · Teeth adjacent to each other to ensure debridement of each group alone.

Patient Grouping

The previous examination and diagnostic procedures

allowed selection of patients matching the criteria of case selection (each patient receive 2 or 4 immediate implants). They were randomly divided into two groups, each group received 12 implants: Group I (Control group): The socket in this group debrided using 2.5 ml of Chlorohexidine 1%. Group II (Study group): The other socket in this group disinfected by Apoza photo activated device (Lit600) which is an LED lamp emitting light in the red spectrum with a wavelength at 635 nm. A watery solution of toluidine blue 0 (TBO) was prepared to concentrations 10 $\mu g/ml$ and stored in the dark container at 4°C until using .5 ml as photosensitizers in the experiments (Figures 1-3).

Postoperative Assessment

Microbial assessment

The specimens are delivered to the microbiology lab within 1 hour which incubated for one day in blood agar diluted to 1:10000 which is non selective highly nutritive and indicator medium for subculture and counting which composed of nutrient broth oxide with 5% sterile blood. Four Specimens were collected two from control group after extraction and after debridement by chlorohexidine. 1%, and two from study group one after extraction and one after photo activation disinfection.

Clinical assessment

Each patient returned for postoperative assessment after 7 days and after 6 months.

The following data of were collected:

Pain: Wong baker faces pain scale and the visual analogue pain scale is used to compare pain after the surgery in both implant sites. The pain scale is an easy method for pain evaluation by the patient on seventh day indicating the degree of pain the patient experienced using simple digits and simple faces expressions.

Edema: Horizontal and vertical facial measurements were taken, the first measurement was taken just before surgery and one measurement post operatively after 7 days.

Implant stability: Implant stability was measured by Osstell once during the surgery and second after 6 months.

Probing depth: Probing depth is measured two times one after 7 days os surgery and one after 6 months. It was recorded on 4 surfaces; mesial, facial, distal and lingual using ASCH periodontal graduated probe inserted in the

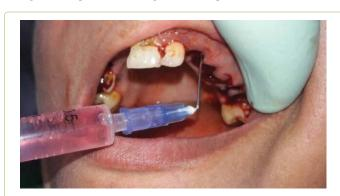

Figure 1: Debridement of left socket by chlorohexidine 0.1%.

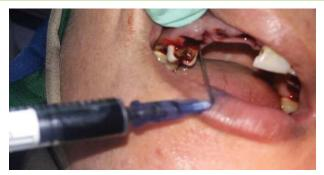

Figure 2: Application of toluidine blue in the right socket.

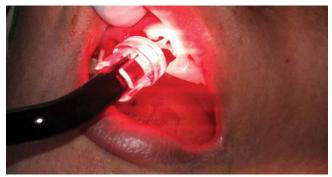

Figure 3: Photo activation disinfection of right socket.

peri-implant sulcus. An individual scores was obtained by calculating the average pocket score from all 4 surfaces of each implant.

Radiographic assessment

Evaluation of the osseointegration following implant placement was radio graphically assessed through sequential indirect digital panoramic radiographs taken in predetermined time intervals immediately postoperatively and after 6 months. The radiographic parameters were fixed through all the study, all digital panoramic radiographs were taken using the same machine and the imaging technique is standardized according to the manufacturer's instruction specifications. All films were processed automatically under the same conditions, so that standardization is obtained also during film processing.

Results

Percentage reduction in bacterial counts

PDT group showed statistically significantly higher mean percentage reduction in bacterial counts than CHX group (Figure 4).

Pain

PDT group showed statistically significantly lower mean pain score than CHX group (Figure 5).

Edema %

PDT group showed statistically significantly lower mean edema % than CHX group (Figure 6).

Implant stability (Osstell)

Immediately post-operative, there was no statistically significant difference between mean values in the two groups.

After 6 months; PDT showed statistically significantly higher mean value than CHX group (Figure 7).

Probing Depth (PD)

Immediately post-operative as well as after 6 months, there was no statistically significant difference between mean values in the two groups (Figure 8).

Bone density (Grey scale)

Immediately post-operative, there was no statistically significant difference between mean Grey scale values in the two groups.

After 6 months; PDT showed statistically significantly higher mean Grey scale value than CHX group (Figure 9).

Discussion

The disadvantage of the placement of implants into the sockets of teeth with periapical lesions is the potential for implant contamination during the initial healing period because of remnants of the infection [10]. Bacteroides species can inhabit tooth periapical lesions while being encapsulated in a polysaccharide that promotes its virulence, survival, and importance in mixed infections. Bacteroidesforsythus

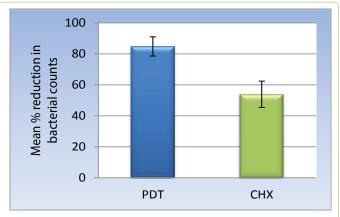

Figure 4: Bar chart representing mean and standard deviation values of percentage reduction in bacterial counts in the two groups.

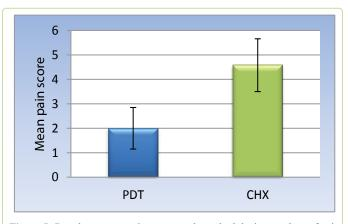

Figure 5: Bar chart representing mean and standard deviaton values of pain scores in the two groups.

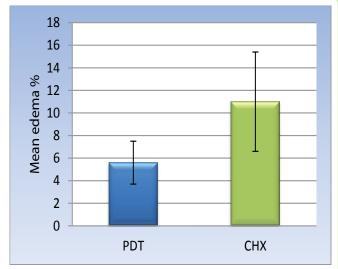

Figure 6: Bar chart representing mean and standard deviaton values for edema % scores in the two groups.

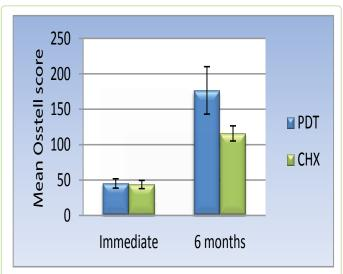

Figure 7: Bar chart representing mean and standard deviaton values for Osstell values in the two groups

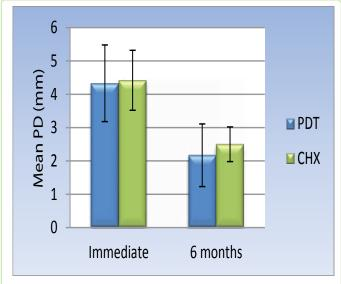

Figure 8: Bar chart representing mean and standard deviaton values for PD values in the two groups.

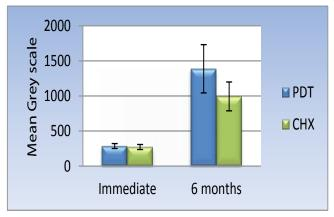

Figure 9: Bar chart representing mean and standard deviaton values for Grey scale values in the two groups.

has been shown to persist in asymptomatic periradicular endodontic lesions and may survive in bone in an encapsulated form after extraction and subsequently infect an implant [11].

The need for alternative efficient and affordable treatment of infections and illness has been imperative due to the widespread and increasing resistance of fungal, bacterial and viral pathogens to common antibiotics and therapies [12]. Photodynamic therapy has been used in recent decades and has been found useful in various diseases.

Medical reports on successful application of photodynamic therapy of different diseases and studies on its effects caused a rapid growing interest in it. Some factors are responsible for its wide spreading such as bactericidal action, immunostimulating, analgesic and bioenergetics action, simplicity of performance, good tolerance by patients, absence of side-effects or adverse reactions and high medico-social and economic efficiency [13].

In our study we found that there was significant total bacterial count reduction on the photodynamic therapy study group more than chlorohexdine group (control side).

Lambrechts et al. explained that PAD using toluidine blue photosensitizer and low power diode laser light has proven to be a safe combination [14]. Several safety issues have been examined as PAD does not give rise to deleterious thermal effect for adjacent tissues, PAD treatment does not cause sensitization and killing of adjacent human cells such as fibroblasts and keratinocytes, neither the dye nor the reactive oxygen species produced from it are toxic to the patient, bacteria are not able to produce resistant strains to the photoactive agent, PAD is effective against different types of microorganisms for root canals as (Enterococcus faecalis, intermedius, Fusobacteriumnucleatum. streptococcus Peptostreptococcus micros, Prevotellaintermedia), Perio pockets and mucosal diseases as (Porphyromonasgingivalis, Actinobacillus actinomycetemcomitans, Fusobacterium nucleatum, Streptococcus sanguinis, Bacteroidesforsythus and Eikenellacorrodens), Sites of peri-implantitis, Deep carious lesions as (Streptococcus mutans, Streptococcus sobrinus, Lactobacillus casei and Actinomycesviscosus) and viral and fungal diseases like oral herpes and candidosis [14].

There are two mechanisms of action that have been proposed for lethal damage caused to bacteria by PAD:

- · DNA damage.
- · Damage to cytoplasmic membrane, allowing cellular contents or inactivation of membrane transport systems and enzymes. Breaks in both single-stranded and double-stranded DNA, the disappearance of the plasmid supercoiled fraction have been detected in both gram positive and gram negative species after PAD.

There is some evidence that PS that can more easily intercalate into double-stranded DNA can easily cause damage. Thus inactivation of membrane enzymes and receptors is also possible [15].

After the statistical analysis of data of the present study revealed that after 7 days, there was significant pain reduction in side of the photodynamic therapy than the other side, this may be attributed to the anti-inflammatory effect of the photodynamic therapy which is responsible for generation of reactive oxygen species (ROS) which is responsible for:

- · Possible inactivation and inhibition of the release of proteolytic enzymes and proinflammatory cytokines.
- · An increased release of interleukin one (IL-I) soluble receptor or of other soluble receptors and antagonists able to neutralize proinfiammatory cytokines such as IL-1, IL-8, IL-12, IL-15 and tumor necrosis factors (TNFs).
- · Conversely the release of immunosuppressive cytokines, such as TGF-B1 and IL-10 may inhibit inflammation.
- · Release of bradykinin and synthesis of inflammatory prostaglandins (PCs) is probably inhibited, with reabsorption of edema and pain relief [16].

These results agree with Von Felbert et al., their research showed pain reduction in patients with multiple actinic keratosis when treated with photodynamic therapy [17].

We revealed in this study that the side of photodynamic therapy through all the periods showed significantly lower mean percentage of facial *edema* than the other side, it attributed this due to photodynamic therapy reacts with biomolecules (antioxidants, PUFA, Proteins), generates ROS responsible for;

- · Release of Bradykinine and synthesis of inflammatory Prostaglandins may be inhibited with reabsorption of edema and pain relief.
- \cdot The release of immunosuppressive cytokines such as TGF- $\beta 1$ and IL-10 may inhibit inflammation.
- · An increased release of Interlukin-1 soluble receptor or of other soluble receptors and antagonists able to neutralize proinflammatory cytokines such as Interlukin-1,8,12,15& TNF.
- · Possible inactivation and inhibition of the release of proteolytic enzymes and pro-inflmmatory cytokines [18].

As for the radiographic assessment, digora software system was used to evaluate the bone density around the

implant. It is taken immediately postoperatively and after 6 months. The results showed significant higher mean percentage of bone density, decrease in probing depth and significant more stability of implant using Osstell in the side of photodynamic therapy. The process of osseointegration involves a sequence of well-orchestrated biological responses initiated following implant placement involving immediate, rapid deposition of blood and interstitial fluid followed by amorphous deposition of proteoglycans and randomly aligned collagen and finally, direct bone apposition [19].

The intricate complexity of cell signaling networks involving growth factors (e.g. bone morphogenetic protein and fibroblast growth factor) and transcriptional factors (e.g. Sox9, Runx2 and Osterix) have all been shown to have pivotal roles in driving peri-implant tissue healing and regeneration gene expression signatures that are being investigated to enable better, predictive clinical responsiveness [20]. TGF-bs have a central role in mediating a diverse range of biological functions in wound healing such as cell migration, proliferation, secretion, differentiation and functions of a broad range of cell types. While TGF-b promotes reepithelization of wounds by promoting keratinocyte migration, it also stimulates extracellular matrix deposition and wound contraction by myofibroblasts. Further, it has potent immunomodulatory roles, both stimulating and inhibiting T-cells. A distinct immunosuppressive role for TGF-b includes its ability to drive development of regulatory T cells via expression of the transcription factor Foxp3 [21].

Low level laser had recently noted to activate latent TGF-B1, TGF-b1 has multiple roles in bone pathophysiology and is a key player in osseointegration [22].

Low level laser therapy increase DNA and RNA synthesis indicating an effect on cell growth and protein synthesis. It is suggested that low laser irradiation results in a small amount of singlet oxygen, which act as a free radical that influences the formation of adenosine triphosphate (ATP) which has an important role in metabolism. So laser irradiation is assumed to intensify the formation of transmembrane electrochemical proton gradients in mitochondria. Thus the efficiency of the proton-motive force is increased and more calcium is released from the mitochondria. The additional calcium transported into cytoplasm is believed to trigger mitosis and/or enhance cell proliferation [23].

Low level laser therapy was to have a pronounced effect on proliferation, differentiation and calcification of cultured osteoblastic cells. Low level laser therapy photoactivates osteoblastic cells, accelerates osteoblastic cell growth and calcification in vitro. Therefore it promotes bone regeneration [24].

Conclusion

From the current study, it could be concluded that:

- · Significant decrease in pain severity in the photo activated disinfection group.
- · Significant decrease in percentage of facial edema in the photo activated disinfection group.

- · Significant increase in bone density around the implant in the side of photodynamic therapy after 6 months suggesting that the photo activated disinfection has biostimulating effect on bone regeneration and apposition.
- · Photodynamic therapy group has a significant antibacterial effect compared to chlorohexidine group.
- · Significant increase in implant stability in photo activated disinfection group.

Immediate implant placement can be considered as a safe, effective and predictable treatment option for restoration of fresh postextraction infected socket when appropriate preoperative procedures are taken to clean and decontaminate the surgical sites.

References

- Adell R, Lekholm U, Rockler B, Brånemark PI (1981) A 15-year study of osseointegrated implants in the treatment of the edentulous jaw. Int J Oral Surg 10: 387-416.
- Naves M, Horbylon BZ, Gomes F, Menezes H, Bataglion C, et al. (2009) Immediate implants placed into infected sockets: a case report with 3-year follow-up. Braz Dent J 20: 254-225.
- 3. Ayangco L, Sheridan PJ (2001) Development and treatment of retrograde peri-implantitis involving a site with a history of failed endodontic and apicoectomy procedures: a series of reports. Int J Oral Maxillofac Implants 16: 412-417.
- 4. Bell C, Diehl D, Bell BM, Bell RE (2011) The immediate placement of dental implants into extraction sites with periapical lesions: a retrospective chart review. J Oral Maxillofac Surg 69: 1623-1627.
- 5. Crespi R, Cappare P, Gherlone E (2010) Fresh-socket implants in periapical infected sites in humans. J Periodontol 81: 378-383.
- NovaesAB, Novaes AB (1998) Immediate implants placedinto infected sites: a histomorphometric study in dogs. Int J Oral Maxillofac Implants 13: 422-427.
- Esposito M, Grusovin MG, De Angelis N, Camurati A, Campailla M, et al. (2015) The adjunctive use of light-activated disinfection (LAD) with FotoSan is ineffective in the treatment of peri-implantitis: 1-year results from a multicentre pragmatic randomised controlled trial. Eur J Oral Implantol 6: 109-119.
- 8. Andrade PF, Garlet GP, Silva JS, Fernandes PG, Milanezi C, et al. (2013) Adjunct effect of the antimicrobial photodynamic therapy to an association of non-surgical and surgical periodontal treatment in modulation of gene expression: a human study. J Photochem Photobiol B 126: 119-125.
- 9. Arweiler NB, Pietruska M, Skurska A, Dolinska E, Pietruski JK, et al. (2014) Nonsurgical treatment of aggressive periodontitis with

- photodynamic therapy or systemic antibiotics. Three-month results of a randomized, prospective, controlled clinical study. Schweiz Monatsschr Zahnmed 123: 532-544.
- 10. Fugazzotto PA (2012) A retrospective analysis of implants immediately placed in sites with and without periapical pathology in sixty-four patients. J Periodontol 83: 182-186.
- 11.Lindeboom JA, Tjiook Y, Kroon FH (2006) Immediate placement of implants in periapical infected sites: a prospective randomized study in 50 patients. Oral Surg Oral Med Oral Pathol Oral Radiol Endod 101: 705-710.
- 12. Winckler KD (2007)Focous on antimicrobial photodynamic therapy (PDT). J Photochem Photobiol 86:43-44.
- Konappa K, Goslinski T (2007) Photodynamic therapy in dentistry. J Dent Res 86: 694-707.
- 14. Lambrechts P, Huybrechts B, Bergmans L, Moisiadis P, Mattar D, et al. (2007)Photoactivated disinfection (PAD). Dental tribune, United Kingdom Edition pp: 20-25.
- 15. Wainwright M (1998) Photodynamic antimicrobial chemotherapy (PACT). J Antimicrob Chemother 42: 13-28.
- 16. Schneider M, Kirfel G, Berthold M, Frentzen M, Krause F, et al. (2012) The impact of antimicrobial photodynamic therapy in an artificial biofilm model. Lasers Med Sci 27: 615-620.
- 17. Von Felbert V, Hoffmann G, Hoff-Lesch S, Abuzahra F, Renn CN, et al. (2010) Photodynamic therapy of multiple actinic keratoses: reduced pain through use of visible light plus water-filtered infrared A compared with light from light-emitting diodes. Br J Dermatol 163: 607-615.
- Nishimura I (2013) Genetic networks in osseointegration. J Dent Res 92: 109S-118S.
- 19.Sporn MB, Roberts AB (1990) TGF-beta:problems and prospects. Cell Regul 1: 875-882.
- 20. Finnson KW, Arany PR, Philip A (2013) Transforming growth factor beta signaling in cutaneous wound healing: lessons learned from animal studies. Adv Wound Care (New Rochelle) 2: 225-237.
- 21. Bonewald LF, Mundy GR (1990) Role of transforming growth factor-beta in bone remodeling. Clin Orthop Relat Res 250: 261-276.
- 22.Smith RA (1995) The effect on TGF-beta 1 on osseointegration. J Calif Dent Assoc 23: 49-53.
- 23. Khadra M, Kasem N, Haanaes HR, Ellingsen JE, Lyngstadaas SP (2004) Enhancement of bone formation in rat calvarial bone defects using low-level laser therapy. Oral Surg Oral Med Oral Pathol Oral Radiol Endod 97:693-700.
- 24. Salah El Din M,Dahaba MM (2001) Effect of diode laser therapy on healing of persistantperiradicular lesions in endodontically treated teeth. Egyptian Dental Journal 47:299-309.

Citation: Alghandour AN, Elsharkawy T, Elshalkamy M, Abdollah A (2018) Immediate Implants Placed in Infected Sockets Using Photodynamic Therapy. Sch J Appl Sci Res Vol: 1, Issu: 1. (43-48).